Case Report

Periodontally accelerated osteogenic orthodontics: A boon in a severe periodontally compromised Class II division 1 malocclusion patient

ABSTRACT

Periodontally accelerated osteogenic orthodontics (PAOO) is a combination of a selective decortication facilitated orthodontic technique and alveolar augmentation. With this technique, one is no longer at the mercy of the preexisting alveolar volume, and teeth can be moved two to three times further than required for traditional orthodontic therapy. It is used to treat moderate-to-severe malocclusions in both adolescents and adults. PAOO technique increases alveolar volume which can provide a more intact periodontium, inturn decreases need for extractions, increases a degree of facial reshaping. This technique also increases the bony support for both the teeth and the overlying soft tissues. Here is a case report which highlights the above-mentioned uses with PAOO technique in a severe periodontally compromised Class II division1 malocclusion patient treated with nonextraction line of orthodontic treatment.

Keywords: Demineralized freeze-dried bone graft, nonextraction, periodontally accelerated osteogenic orthodontics, periodontally compromised

INTRODUCTION

We live in a fast-paced world and society. Hence, our patients also seek for fast and quick treatment procedures for their malocclusions. Periodontally accelerated osteogenic orthodontics (PAOO) is one of the effective procedures in accelerating orthodontic tooth movement and also increases net alveolar volume after orthodontic treatment. It is a combination of a selective decortication facilitated orthodontic technique and alveolar augmentation.[1] It can be used to treat moderate-to-severe malocclusions in both adolescents and adults and can reduce the need for extractions. With the increasing number of adults and even some nongrowing adolescents with periodontal problems considering orthodontic treatment, the PAOO technique can be an attractive treatment option and be a "win-win" situation for the orthodontist, the periodontist, and the patient. [2,3] PAOO can also play an important role in the comprehensive treatment of a patient's occlusal and esthetic needs.[4]

Access this article online

Quick Response Code

Website:

www.orthodrehab.org

DOI:

10.4103/ijor.ijor_28_18

This article illustrates in detail the effect of orthodontic treatment in a Class II division 1 malocclusion patient with severe periodontally compromised upper central incisors which was treated with nonextraction line of orthodontic treatment along with the aid of PAOO technique and to discuss the surgical and the orthodontic steps involved.

VAGDEVI HOSUR KANTHARAJU, RAVINDRA SHIVAMURTHY¹, PAVITHRA UNTAGODU SHAMANNA²

Department of Orthodontics and Dentofacial Orthopaedics, M R Ambedkar Dental College and Hospital, Bengaluru, ¹Department of Periodontics, JSS Dental College and Hospital, Mysore, ²Private Practitioner, Orthodontics and Dentofacial Orthopaedics, Bangalore, Karnataka, India

Address for correspondence: Dr. Vagdevi Hosur Kantharaju, Department of Orthodontics and Dentofacial Orthopaedics, M R Ambedkar Dental College and Hospital, Bengaluru, Karnataka, India.

E-mail: vagdevihk@gmail.com

This is an open access journal, and articles are distributed under the terms of the Creative Commons Attribution-NonCommercial-ShareAlike 4.0 License, which allows others to remix, tweak, and build upon the work non-commercially, as long as appropriate credit is given and the new creations are licensed under the identical terms.

For reprints contact: reprints@medknow.com

How to cite this article: Kantharaju VH, Shivamurthy R, Shamanna PU. Periodontally accelerated osteogenic orthodontics: A boon in a severe periodontally compromised Class II division 1 malocclusion patient. Int J Orthod Rehabil 2019;10:53-6.

CASE REPORT

A 27-year-old female patient had a complaint of forwardly placed upper front teeth with spacing between the teeth. Initial examination revealed poor periodontal conditions with gingival recession and bone loss seen in relation to 11, 21 (buccal and palatal), and 26 (furcation involvement). 41, 42, and 31 were previously extracted due to severe mobility. Extraorally, patient had euryprosopic facial pattern with convex profile and incompetent lips. Intraorally, upper anteriors were severly proclined with Class II molar relation on the left side and endon on the right side. Spacing of 12 mm in the upper arch and scissor bite in relation to 15 and 45 with extruded 32 and 33 [Figures 1 and 2] is the pretreatment lateral cephalogram and pretreatment OPG which shows impacted 43. Cephalometric findings with Steiner's analysis showed a Class II Division 1 skeletal pattern, ANB of 5° and hypodivergent mandible. Upper1 - NA of 17 mm and 46° along with interlabial gap of 5 mm.

Treatment objectives were to level and align the upper and lower arches, to consolidate the spacing and to correct the proclination in relation to upper arch. Molar relation is also to be corrected bilaterally. Appropriate treatment plan was made through an interdisciplinary approach and PAOO was decided, mainly for the purpose of increasing the periodontal support for the tooth movement.

Treatment progress

Initial phase of treatment started with periodontal therapy which involved oral prophylaxis, root planning, and debridement. Followed by comprehensive orthodontic care with PAOO technique was used to accelerate the tooth

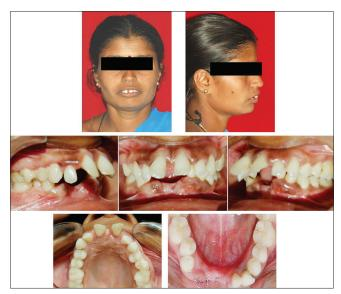

Figure 1: Pretreatment extraoral and intraoral photographs

movement and to increase the periodontal support. Since there was already an existing space of 12 mm in the upper arch, it was decided for nonextraction line of treatment. The fixed orthodontic appliance (0.022 slot MBT bracket system) was placed onto the upper arch only. Maxillary arch was fully leveled and aligned using the increasing size of nickel-titanium alloy wires (0.014", 0.016", 0.019 \times 0.025"-rectangular). Bite opening was achieved once 0.019 \times 0.025 stainless steel wire was placed along with anterior bite plate bite. Later, mandibular arch was banded and bonded with a similar sequence of wires as with that of maxillary arch were placed.

Surgical technique

Surgical procedure for PAOO was performed after obtaining the consent of the patient. Under local anesthesia, full-thickness mucoperiosteal flaps were raised with sulcular incisions while preserving interdental papilla on the buccal sides of maxillary anterior regions only, which showed dehiscence in relation to 11. No flap elevation or corticotomy was performed on the palatal side in this case. Vertical corticotomy cuts were performed with round burs with water irrigation and in between roots from the mesial of canine to the mesial of the opposing canine. These vertical cuts were extended approximately 2 mm past the apices of the teeth stopped about 2 mm short of the alveolar crests. Both corticotomy cuts and perforations were extended through the entire thickness of the cortical plate, just barely into the cancellous bone. Adequate bioabsorbable grafting material, i.e., demineralized freeze-dried bone with nano-hydroxyapatite bone particle, was placed over the decortication site. The surgical sites were vigorously irrigated with saline before flap repositioning and interrupted sutures were placed [Figure 3]. Analgesics and adjunctive antibiotics were prescribed for 1 week.[5]

After PAOO procedure, upper and lower arch 0.019×0.025 SS wires were placed along with it. Class 2 elastics were used to close the spacing, to correct molar relation and upper anterior proclination. The orthodontic adjustments were made at 2-week

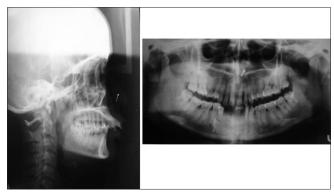

Figure 2: Pretreatment lateral cephalogram and orthopantomogram

Kantharaju, et al.: PAOO - Boon in a periodontally compromised patient

intervals, and removable clear plastic retainers were utilized after debonding which also acted as a provisional bridge. Ideal esthetics and functional results were achieved along with straight profile and competent lips. Class I occlusion was obtained along with correction of severe proclination. Periodontal condition and bone support of the patient improved drastically as shown in posttreatment intra- and extra-oral photographs [Figure 4]. Posttreatment lateral cephalogram and OPG are shown in Figure 5. Cephalometric findings showed reduction of Upper 1 – NA from 17 mm and 46°–5° mm and 20° (Steiner's analysis).

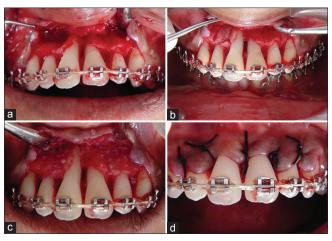

Figure 3: (a) Mucoperiosteal flap reflection, (b) Y-cut and vertical osteotomy, (c) demineralized freeze-dried bone graft material with nanohydroxyappetite bone particle, (d) interrupted sutures placed

DISCUSSION

PAOO technique provides an increased net alveolar volume, and one is no longer at the mercy of the preexisting alveolar volume. Teeth can be moved two to three times further in (1/3) to (1/4) the time required for traditional orthodontic therapy.^[6,7]

The alveolar augmentation can correct the dentoalveolar defecting that presumptively results when the teeth are tipped labially and can also provide for a degree of subtle facial "morphing." Very frequently there are preexisting alveolar inadequacies such as fenestrations and dehiscences over the root surfaces. [6,7] As long as the root surfaces in these defects are vital and as long as there has been no apical epithelial migration, these alveolar deficiencies can be corrected with the alveolar augmentation which is in conclusion with the present case report.

PAOO technique is an interdisciplinary collaboration that has integrated the use of traditional orthodontic tooth movement in conjunction with periodontal tissue engineering and regenerative surgery. Hence this technique differs from prior techniques by the additional step of alveolar bone grafting. This additional step is believed to be responsible for the increase in posttreatment alveolar bone width, which may be responsible for enhanced long-term orthodontic stability.

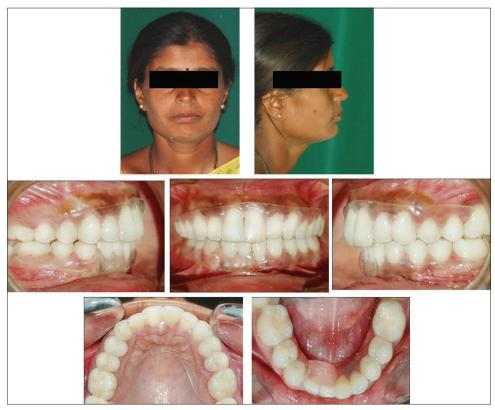

Figure 4: Posttreatment extraoral and intraoral photographs

Kantharaju, et al.: PAOO - Boon in a periodontally compromised patient

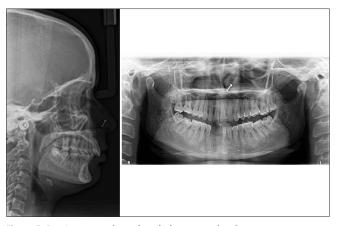

Figure 5: Posttreatment lateral cephalogram and orthopantomogram

Significance of the increase of the rate of tooth movement, however, pales in comparison to the fact that the teeth can be moved two to three times further than would be possible with traditional orthodontics alone, and that the cases can be completed with an increased alveolar bone volume. ^[10] The current article concurs all these previously published findings on PAOO technique.

CONCLUSIONS

Cases which were treated with PAOO technique have shown an increased alveolar bone volume as seen in the present case report. It also increased alveolar volume which inturn provided a more intact periodontium, increased the bony support for both the teeth and the overlying soft tissues. From an esthetic perspective, the PAOO technique not only addressed tooth alignment and periodontal condition but also the facial features.

Declaration of patient consent

The authors certify that they have obtained all appropriate patient consent forms. In the form the patient(s) has/have given his/her/their consent for his/her/their images and other

clinical information to be reported in the journal. The patients understand that their names and initials will not be published and due efforts will be made to conceal their identity, but anonymity cannot be guaranteed.

Financial support and sponsorship

Nil.

Conflicts of interest

There are no conflicts of interest.

REFERENCES

- Wilcko MT, Wilcko WM, Bissada NF. An evidence-based analysis of periodontally accelerated orthodontic and osteogenic techniques: A synthesis of scientific perspective. Semin Orthod 2008;14:305-16.
- Amit G, Jps K, Pankaj B, Suchinder S, Parul B. Periodontally accelerated osteogenic orthodontics (PAOO) – A review. J Clin Exp Dent 2012;4:e292-6.
- Sirisha K, Srinivas M, Ravindranath D, Gowd P. Wilckodontics A novel synergy in time to save time. J Clin Diagn Res 2014;8:322-5.
- Suchetha A, Lakshmi P, Prasad K, Akanksha G, Sm A, Darshan M, et al. PAOO for faster function, aesthetics and harmony. N Y State Dent J 2014;80:53-7.
- Karanth S, Ramesh A, Thomas B, John AM. Periodontally accelerated osteogenic orthodontics: Review on a surgical technique and a case report. J Interdiscip Dent 2012;2:179-84.
- Wilcko WM, Wilcko T, Bouquot JE, Ferguson DJ. Rapid orthodontics with alveolar reshaping: Two case reports of decrowding. Int J Periodontics Restorative Dent 2001;21:9-19.
- Wilcko WM, Ferguson DJ, Bouquot JE, Wilcko T. Rapid orthodontic decrowding with alveolar augmentation: Case report. World J Orthodont 2003;4:197-505.
- Adusumilli S, Yalamanchi L, Yalamanchili PS. Periodontally accelerated osteogenic orthodontics: An interdisciplinary approach for faster orthodontic therapy. J Pharm Bioallied Sci 2014;6:S2-5.
- Murphy KG, Wilcko MT, Wilcko WM, Ferguson DJ. Periodontal accelerated osteogenic orthodontics: A description of the surgical technique. J Oral Maxillofac Surg 2009;67:2160-6.
- Bell WH, Finn RA, Buschang PH. Accelerated orthognathic surgery and increased orthodontic efficiency: A paradigm shift. J Oral Maxillofac Surg 2009;67:2043-4.